

Hyperbaric Oxygen Treatments for Chronic Diabetic Ulcer – Left Lower Leg



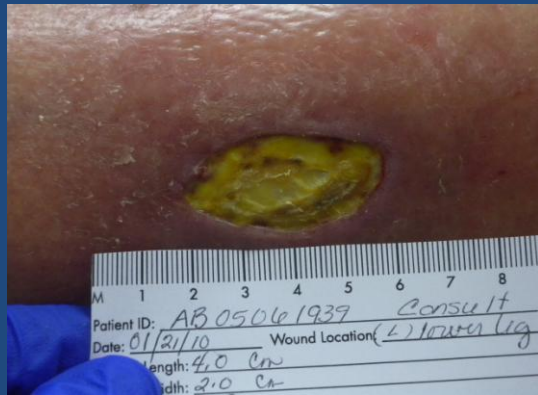

Figure 1: Initial Visit

1/21/10



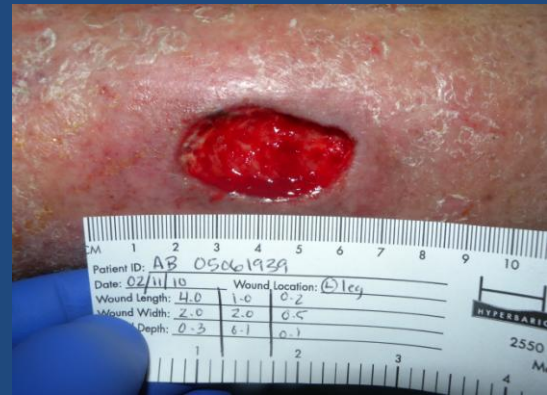

Figure 2: Treatment #7

2/11/10



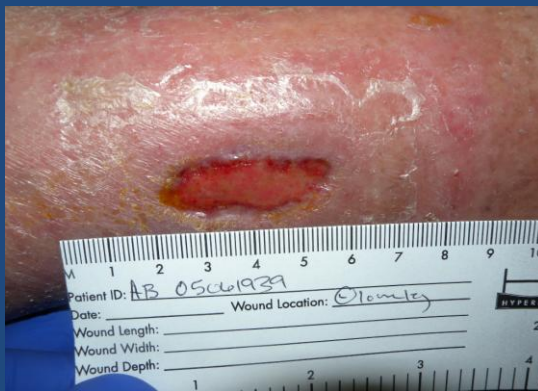

Figure 3: Treatment #29

4/2/10



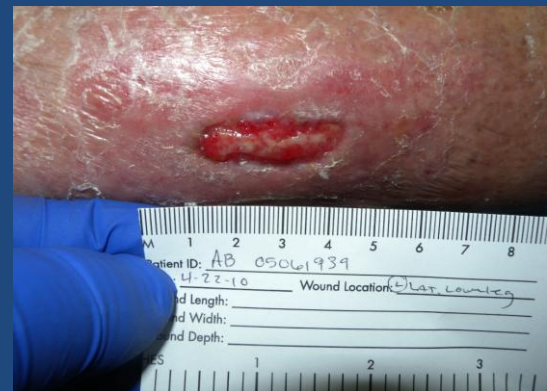

Figure 4: Treatment #40

4/22/10



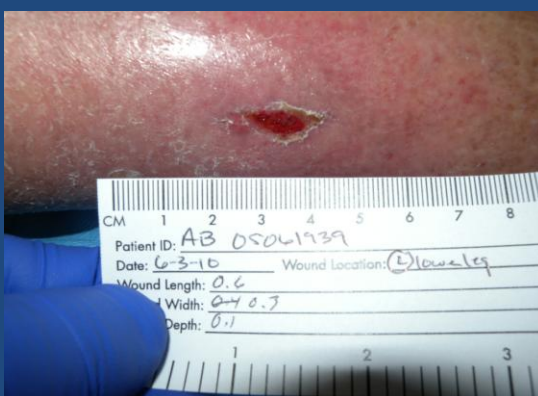

Figure 5: Treatment #49

6/3/10



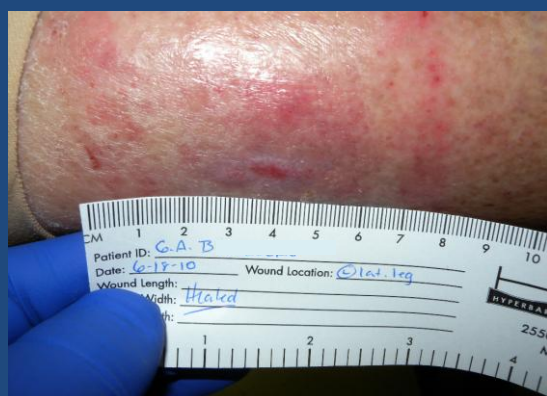

Figure 6: Final Visit

6/18/10

The patient, a 70-year-old white male, noted difficulty with his lower left leg. The patient was initially treated with intravenous antibiotics secondary to cultures positive for streptococcus. The wound continued to worsen after completing antibiotic treatment. He was referred to HyOx Medical Treatment Center for adjunctive hyperbaric oxygen therapy. The patient participated in 52 treatments to heal his Wagner Grade III diabetic wound.

Result: Healing.

NW Atlanta 2550 Windy Hill Road • Suite 110 • Marietta, Georgia 30067 • Phone 678.303.3200 • Fax 678.303.3205
Gwinnett 500 Medical Center Boulevard • Suite 170 • Lawrenceville, Georgia 30046 • Phone 678.672.1640 • Fax 678.672.1647