

## Hyperbaric Oxygen Treatments for Chronic Osteomyelitis – Left Great Toe



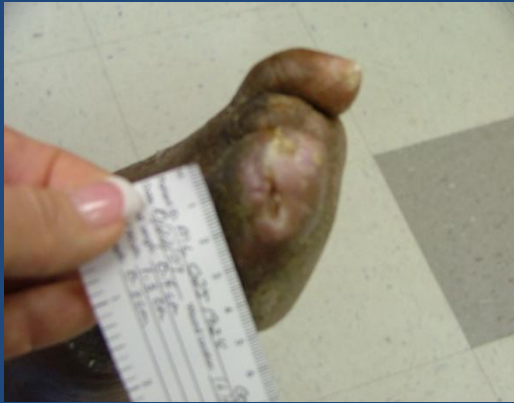

Figure 1: Initial Visit

10/22/07



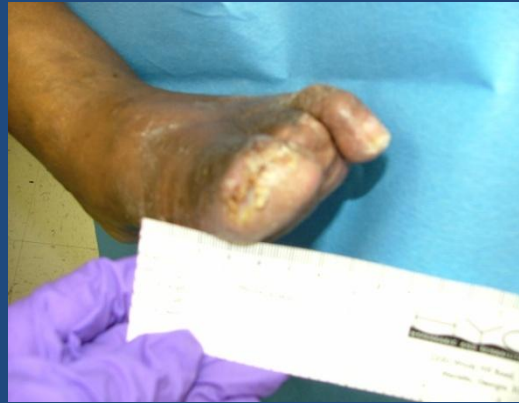

Figure 2: Treatment #10

11/26/07



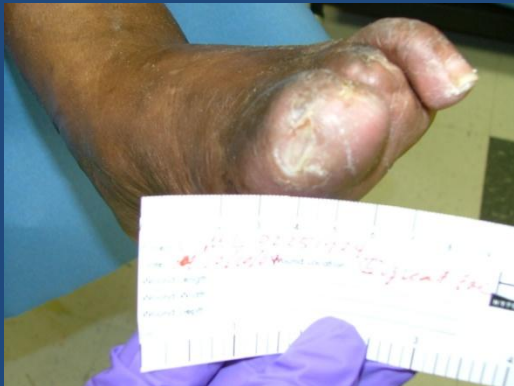

Figure 3: Treatment #18

12/10/07



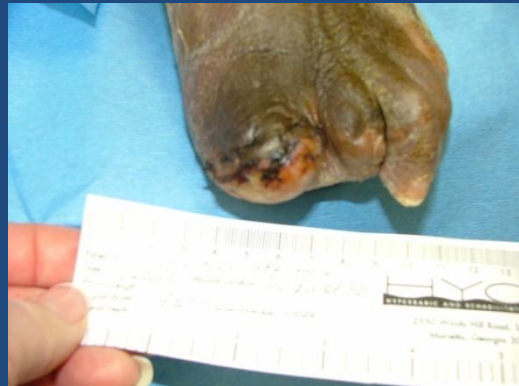

Figure 4: Treatment #23

12/27/07



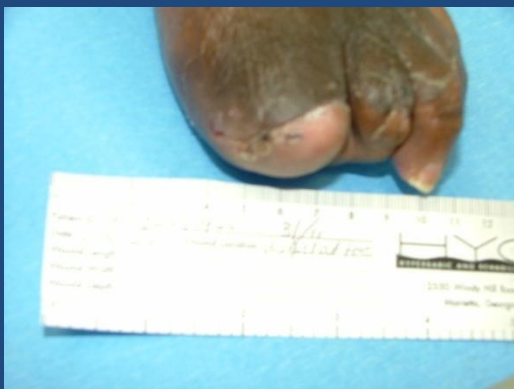

Figure 5: Treatment #31 – (#11 Post Op)

1/14/08



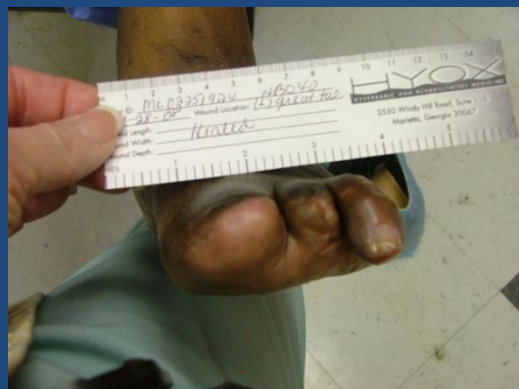

Figure 6: Treatment #41 – (#21 Post Op)

1/28/08

This 83-year-old diabetic female was referred to HyOx Medical Treatment Center for chronic osteomyelitis of the left great toe. The patient had difficulty with her left foot for approximately 18 months. She first lost her left second toe and then had an amputation of the left great toe. The patient participated in 42 hyperbaric oxygen treatments over a three-month span.

**Result:** At discharge, the patient showed good healing progression and the chronic osteomyelitis was resolved.

**NW Atlanta** 2550 Windy Hill Road • Suite 110 • Marietta, Georgia 30067 • Phone 678.303.3200 • Fax 678.303.3205  
**Gwinnett** 500 Medical Center Boulevard • Suite 170 • Lawrenceville, Georgia 30046 • Phone 678.672.1640 • Fax 678.672.1647