

Hyperbaric Oxygen Treatments for Chronic Osteomyelitis – Right Femur & Tibia



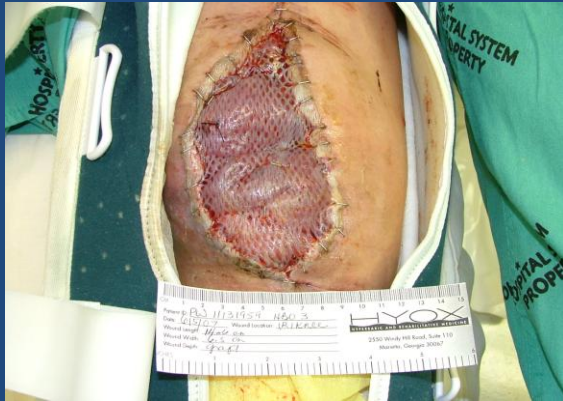

Figure 1: Initial Visit

6/5/07



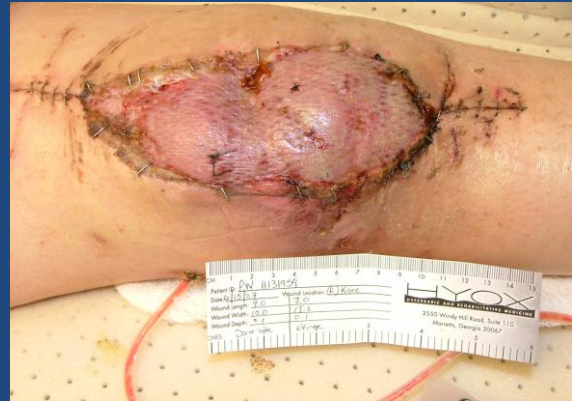

Figure 2: Treatment #9

6/15/07



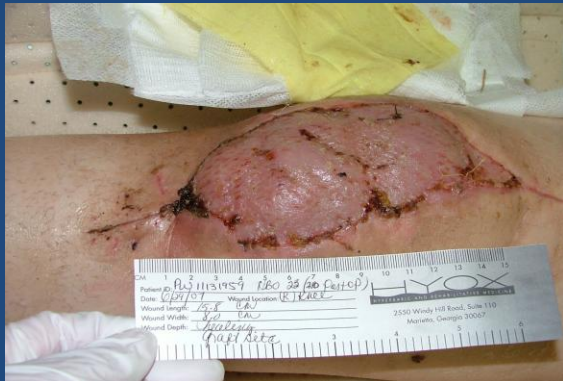

Figure 3: Treatment #19

6/29/07



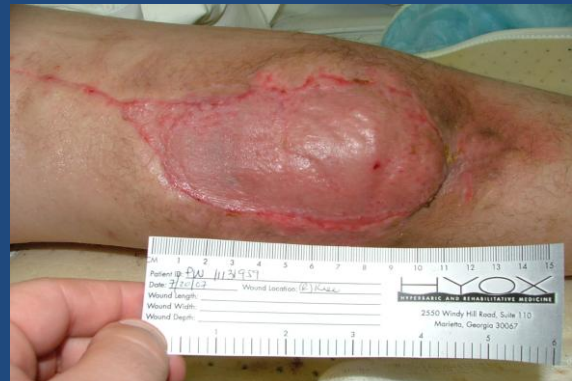

Figure 4: Treatment #33

7/20/07



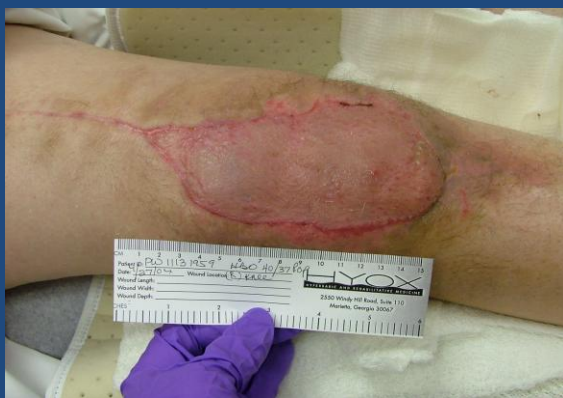

Figure 5: Treatment #38

7/27/07



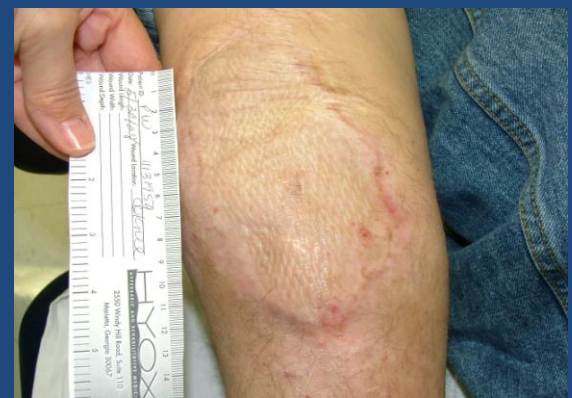

Figure 6: Follow-Up Visit

5/30/08

This 47-year-old male was referred to HyOx Medical Treatment Center for hyperbaric oxygen therapy for chronic osteomyelitis of the right femur and tibia following total knee replacement surgery. Treatments were administered during his stay in a long term acute care hospital setting. The patient participated in 46 hyperbaric oxygen treatments over a 3-month span.

Result: Infection resolved and wound healed.

NW Atlanta 2550 Windy Hill Road • Suite 110 • Marietta, Georgia 30067 • Phone 678.303.3200 • Fax 678.303.3205
Gwinnett 500 Medical Center Boulevard • Suite 170 • Lawrenceville, Georgia 30046 • Phone 678.672.1640 • Fax 678.672.1647