

Hyperbaric Oxygen Treatments for Failed Flap – Right Knee



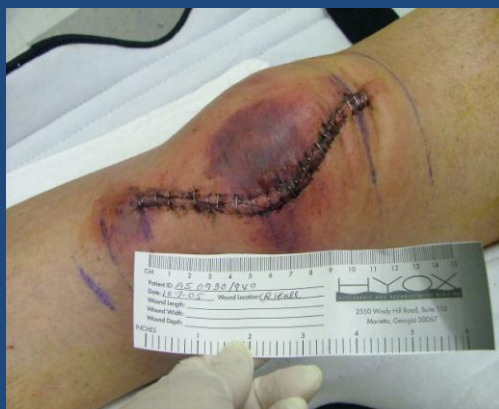

Figure 1: Initial Visit 10/7/05



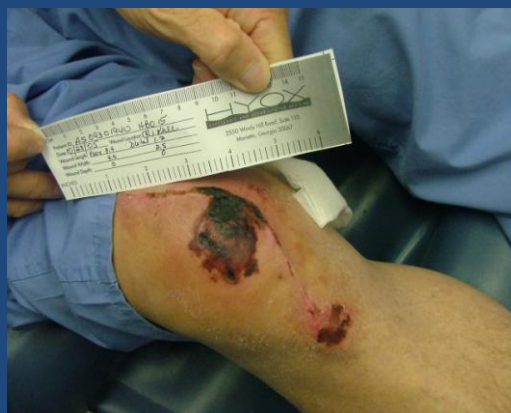

Figure 2: Treatment #16 10/28/05



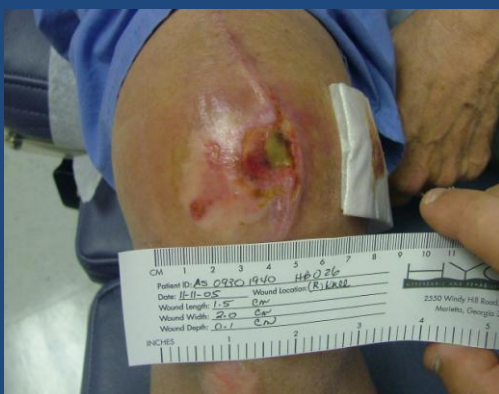

Figure 3: Treatment #26 11/11/05



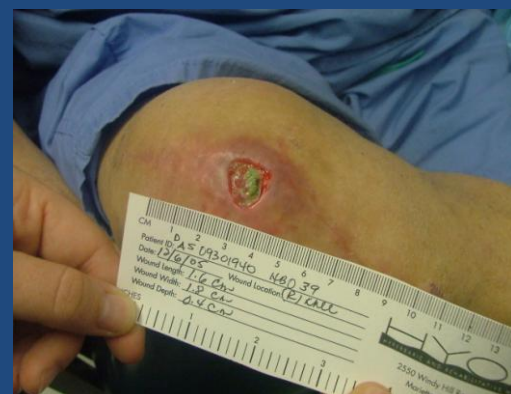

Figure 4: Treatment #39 12/6/05



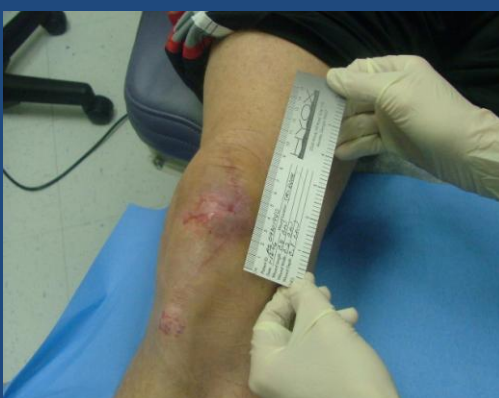

Figure 5: Treatment #49 1/12/06



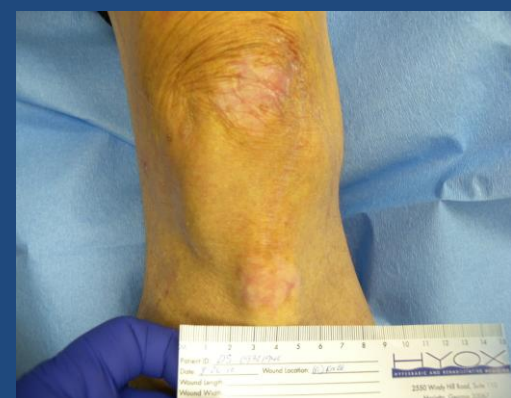

Figure 6: Follow-Up Visit 8/26/06

This 65-year-old male was referred to HyOx Medical Treatment Center when the surgery site became dusky following a right knee patellofemoral replacement surgery and an arteriolar occlusion secondary to surgical procedure. The patient completed 55 hyperbaric treatments.

Result: The anterior skin of the patient's knee was salvaged.

NW Atlanta 2550 Windy Hill Road • Suite 110 • Marietta, Georgia 30067 • Phone 678.303.3200 • Fax 678.303.3205
Gwinnett 500 Medical Center Boulevard • Suite 170 • Lawrenceville, Georgia 30046 • Phone 678.672.1640 • Fax 678.672.1647