

Hyperbaric Oxygen Treatments for Non-Healing Wagner Grade III Wound – Left Knee



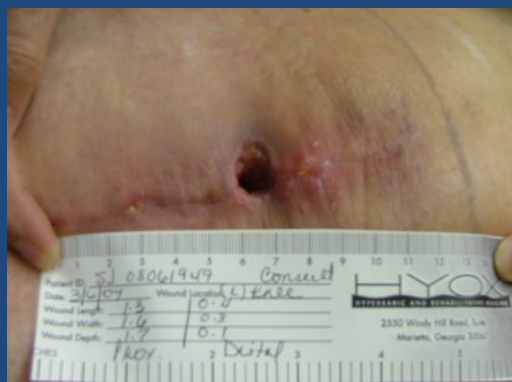

Figure 1: Initial Consult

3/6/07



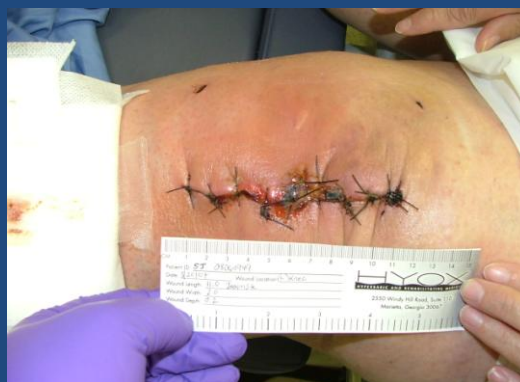

Figure 2: Treatment #5

3/20/07



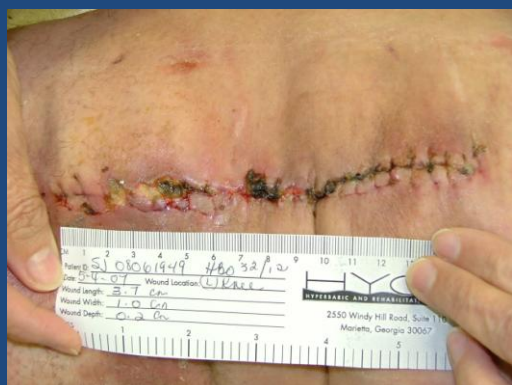

Figure 3: Treatment #32 (#12 Post-Op)

5/4/07



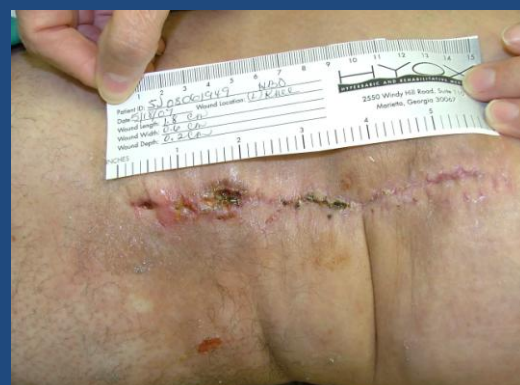

Figure 4: Treatment #41 (#21 Post-Op)

5/18/07



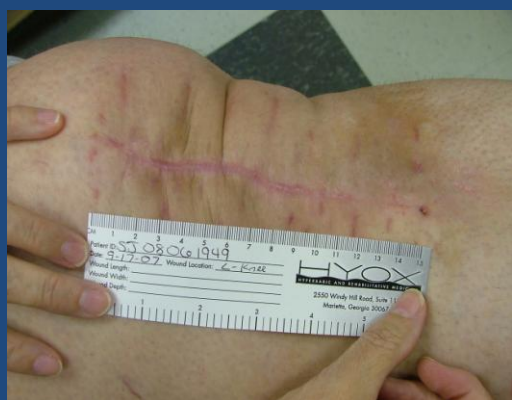

Figure 5: Treatment #68 (#48 Post-Op)

9/17/07



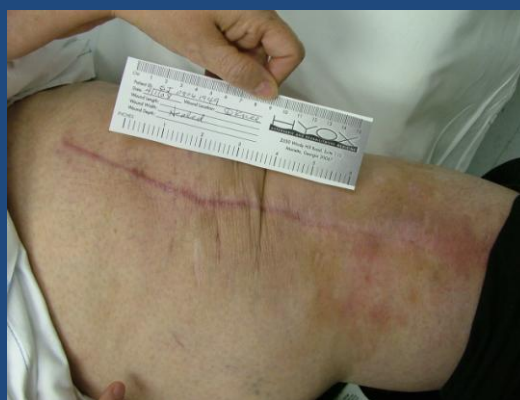

Figure 6: Follow-Up Visit

4/1/08

The patient, a 57-year-old female, status post left total knee replacement was noted to have dehiscence and some difficulty with wound healing over the anterior distal incision site. The patient was referred to HyOx Medical Treatment Center where she participated in 70 hyperbaric oxygen treatments (50 post-operative).

Result: Healing at incision site and the patient is ability ambulate without any assistive device.