

Hyperbaric Oxygen Treatments for Failure of Flap - Nose



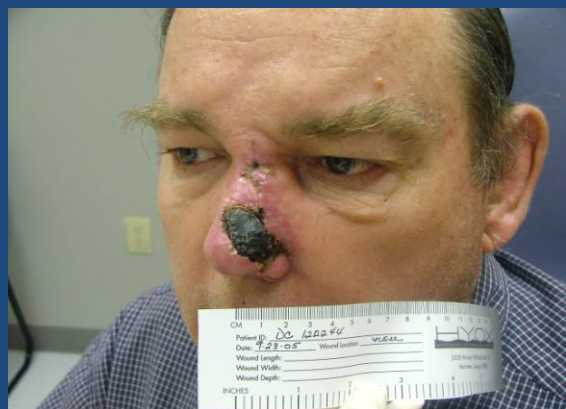

Figure 1: Initial Visit

9/23/05



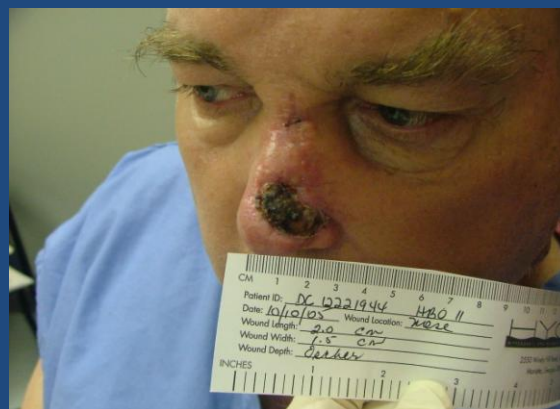

Figure 2: Treatment #11

10/10/05



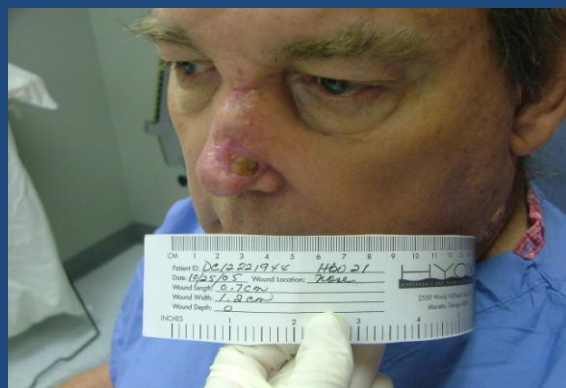

Figure 3: Treatment #21

10/25/05



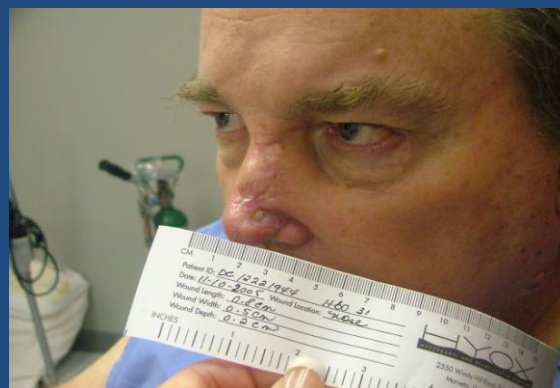

Figure 4: Treatment #31

11/10/05



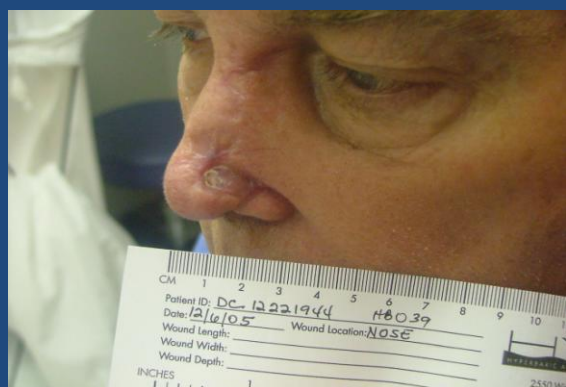

Figure 5: Treatment #39

12/6/05



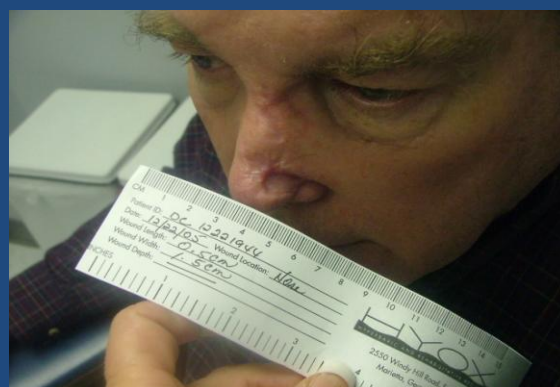

Figure 6: Final Visit

12/22/05

This 61-year-old male was referred to HyOx Medical Treatment Center with a failure of left posterior auricular skin graft to the left nose. The skin graft failure happened secondary to prior removal of skin cancer. The patient received a total of 40 hyperbaric oxygen treatments.

Result: Healing with no further surgical intervention needed.