

## Hyperbaric Oxygen Treatments for Necrotizing Fasciitis – Post-Surgical Wound Infection



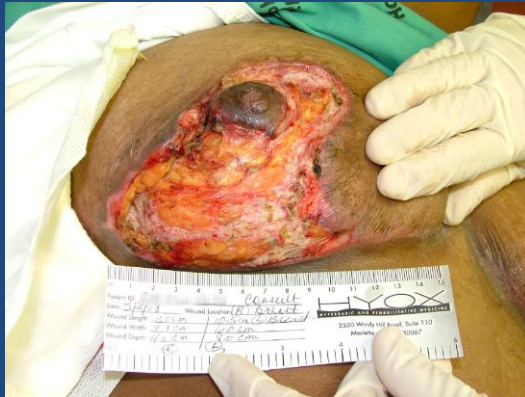

Figure 1: Initial Visit

5/2/08



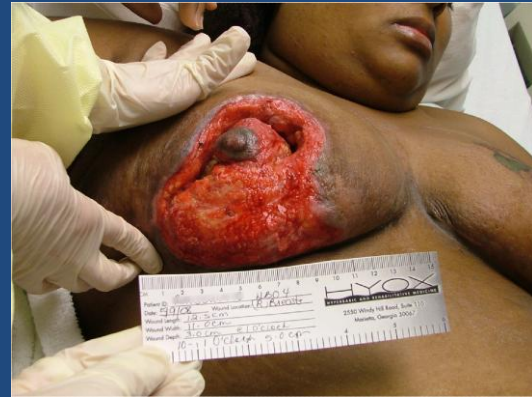

Figure 2: Treatment #5

5/9/08



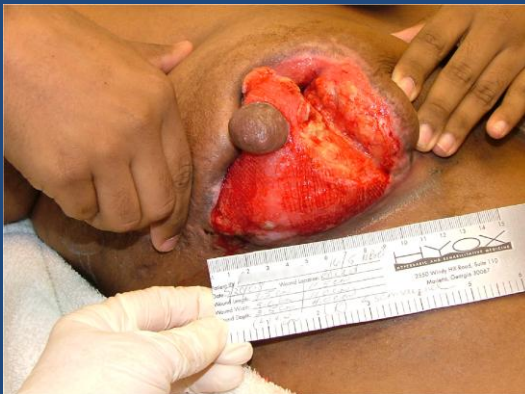

Figure 3: Treatment #16

5/30/08



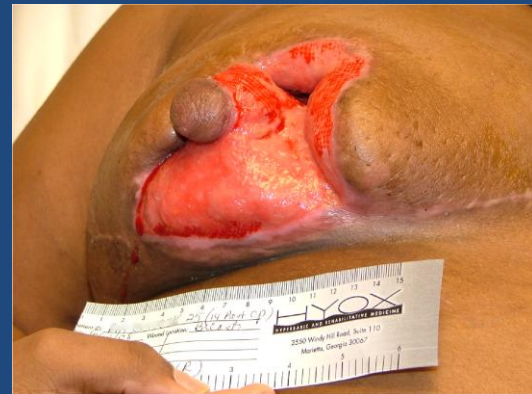

Figure 4: Treatment #25

6/12/08



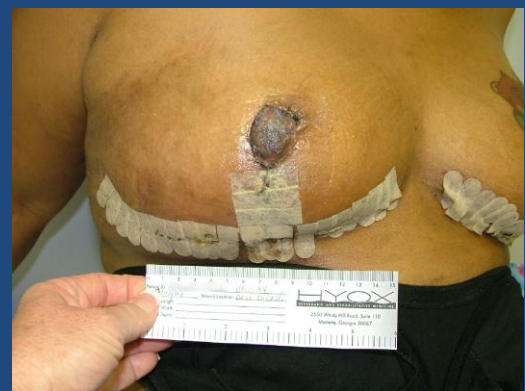

Figure 5: Treatment #35 – (#9 Post-Closure) 6/20/08



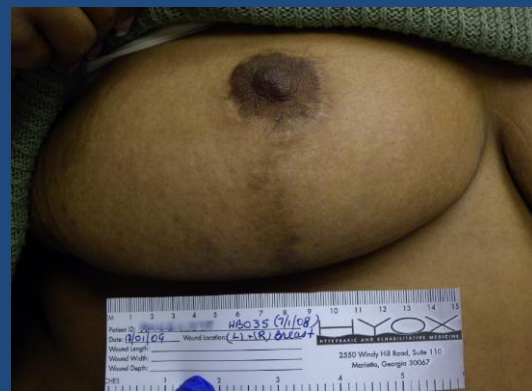

Figure 6: Follow-Up Visit

12/1/08

The patient, a 29-year-old female, originally had elective bilateral breast reduction secondary to a macromastia. The patient was referred to HyOx Medical Treatment Center where she completed status post 35 hyperbaric oxygen treatments with 26 post-debridement and nine post-closure treatments.

**Result:** Healing and pain resolution.