

Hyperbaric Oxygen Treatments for Soft Tissue Radiation Necrosis – Left Breast

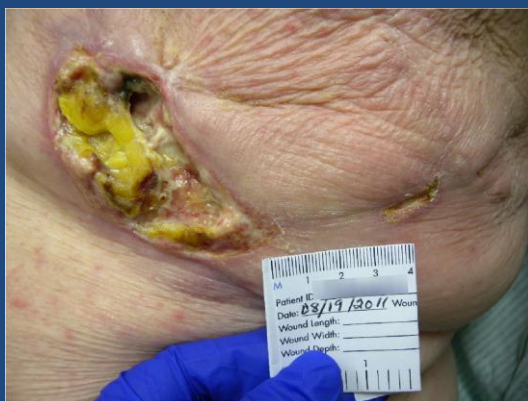

Figure 1: Initial Consult

8/19/2011

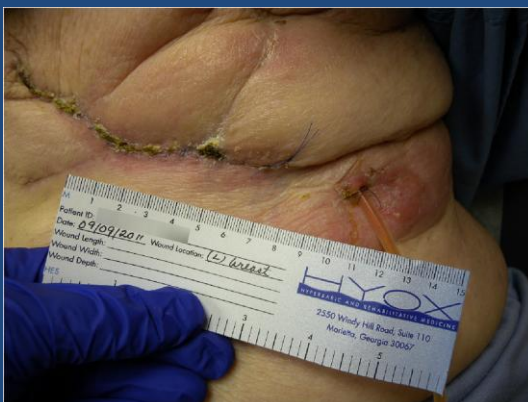

Figure 2: Treatment #5

9/9/2011

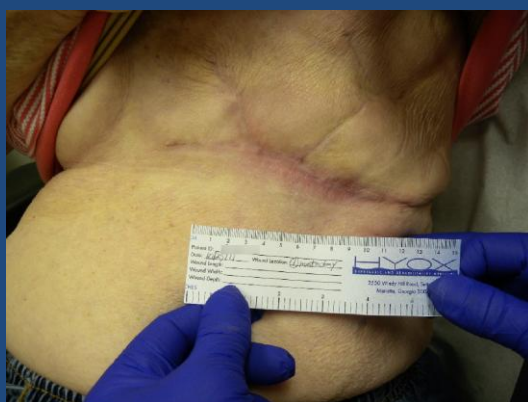

Figure 3: Follow-Up Visit

10/25/2011

The patient, a 79-year-old female, underwent surgery on 07/19/2011 for recurrent ductal carcinoma in situ of the left breast. She underwent an initial lumpectomy in 2006 for left breast ductal carcinoma, with subsequent radiation with MammoSite of 3400 cGy. The patient had difficulty with healing from the initial surgery for approximately 18 months. Since her recent surgery, the patient's wound became larger. She was referred to HyOx Medical Treatment Center and participated in eight hyperbaric oxygen therapy treatments.

Result: Healing.

NW Atlanta 2550 Windy Hill Road • Suite 110 • Marietta, Georgia 30067 • Phone 678.303.3200 • Fax 678.303.3205
Gwinnett 500 Medical Center Boulevard • Suite 170 • Lawrenceville, Georgia 30046 • Phone 678.672.1640 • Fax 678.672.1647