

Hyperbaric Oxygen Treatments for Soft Tissue Radiation Necrosis – Right Hand



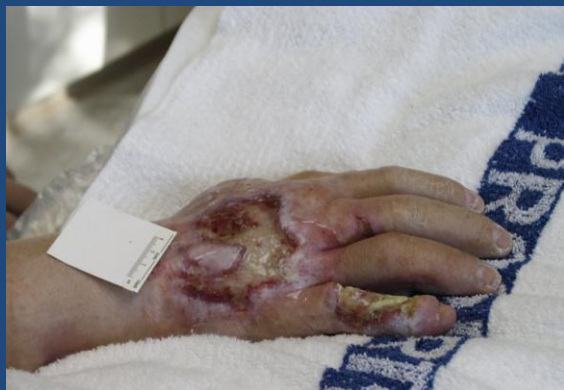

Figure 1: Initial Visit

5/11/99



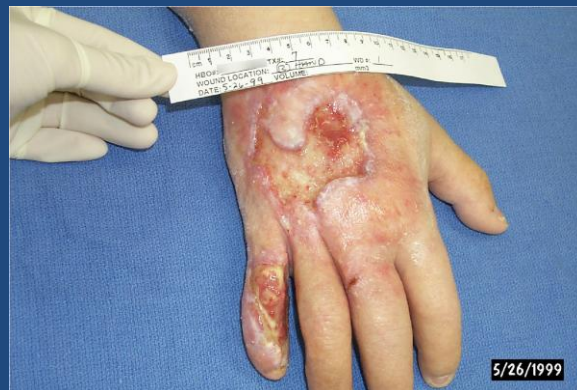

Figure 2: Treatment #7

5/26/99

5/26/99



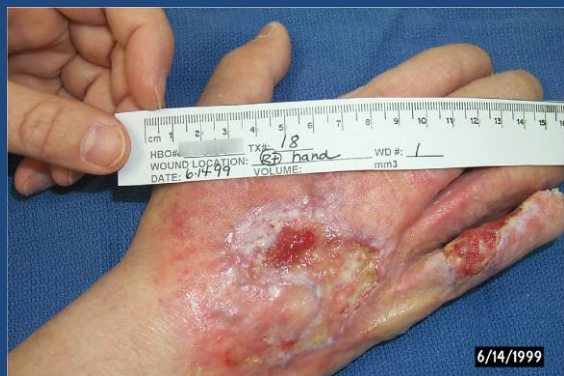

Figure 3: Treatment #18

6/14/99



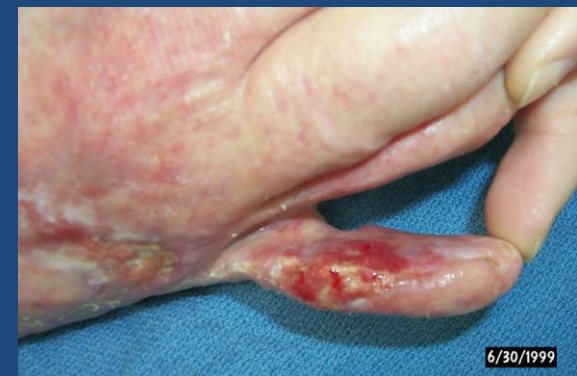

Figure 4: Treatment #39

6/30/99

6/30/99



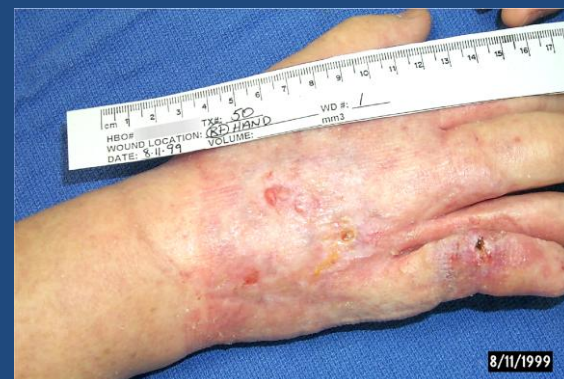

Figure 5: Treatment #50

6/11/99



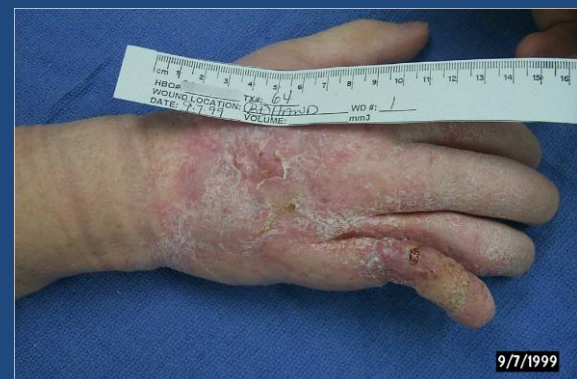

Figure 6: Follow-Up Visit

9/7/99

9/7/99

This 41-year-old male was referred to HyOx Medical Treatment Center with soft tissue radiation necrosis of the right hand following a long history of radiation treatment for T-cell lymphoma and a lengthy traditional wound care regimen. The patient received a total of 50 hyperbaric oxygen treatments.

Result: Healing without requiring a skin graft.